# JMSCR Vol||05||Issue||11||Page 30094-30097||November

2017

www.jmscr.igmpublication.org Impact Factor 5.84 Index Copernicus Value: 71.58 ISSN (e)-2347-176x ISSN (p) 2455-0450 crossref DOI: \_https://dx.doi.org/10.18535/jmscr/v5i11.45



Journal Of Medical Science And Clinical Research An Official Publication Of IGM Publication

#### Case Report

## **Concurrent Occurrence of Choroidal, Optochaismatic and Intracranial Tuberculomas: A Paradoxical Reaction of Anti Tubercular Drugs**

Authors

**Pratibha Prasad<sup>1</sup>**, **Vikas Kumar Gupta<sup>2</sup>**, **Amita Bhargava<sup>3</sup>**, **Khichar Shubhakaran<sup>4</sup>** <sup>1</sup>D.M. Neurology, Senior Resident, Department of Neurology , Dr. S.N. Medical College, Rajasthan University Of Health Science, Jodhpur – 342001, Rajasthan, India

<sup>2</sup>M.D. Pathology, Department of Pathology, Institute of Medical Science, Banaras Hindu University, Varanasi – 221005, U.P. , India

<sup>3</sup>D.M. Neurology, Professor and Head, Department of Neurology, Dr. S.N. Medical College, Rajasthan University Of Health Science, Jodhpur – 342001, Rajasthan, India

<sup>4</sup>D.M. Neurology, Professor, Department of Neurology, Dr. S.N. Medical College, Rajasthan University Of Health Science, Jodhpur – 342001, Rajasthan, India

Corresponding Author

#### Pratibha Prasad

D.M. Neurology, Senior Resident, Department of Neurology, Dr. S.N. Medical College, Rajasthan University Of Health Science, Jodhpur – 342001, Rajasthan, India Email: pratibhaprasad12@gmail.com

#### Abstract

Paradoxical response in CNS tuberculosis poses a diagnostic challenge in the management. We describe a 35 year-old immunocompetent female with documented tubercular meningitis with normal fundus and visual acuity without any history of tuberculosis and antitubercular drugs therapy (ATT), being treated with first line ATT, who 4 months later , developed visual impairment in both eyes. Funduscopy showed the presence of a choroidal tuberculoma in her left eye. Brain MRIs revealed multiple tuberculomas intracranially and around the optic chaisma. ATT with addition of high dose steroid was continued. Following 2 years, she had no visual deficit. She was diagnosed with concurrent development of intracranial, optochaismatic and choroidal tuberculomas as a paradoxical reaction to ATT which is a rare occurrence and is yet not reported to our knowledge .Visual impairment developing in a patient on treatment with ATT should give rise to a suspicion of rare occurrence of optochiasmatic and choroidal tuberculomas thus preventing vision loss.

Keywords: Choroidal, optochaismatic tuberculoma, intracranial tuberculoma,

#### Introduction

Paradoxical response has been defined as recurrence or appearance of fresh symptoms, physical and radiological signs in a patient who had previously shown improvement with appropriate antitubercular therapy (ATT). There is now need for greater understanding regarding the rare presentations, diagnosis and management of paradoxical response in CNS tuberculosis.

2017

Tuberculomas may rarely develop during treatment of Tubercular meningitis (TBM) around the anterior optic pathway including the optic nerve, optic chiasm , threatening vision <sup>(1)</sup>. We describe a paradoxical occurrence of concurrent choroidal, optochaismatic and multiple intracranial tuberculomas in an immunocompetent patient during the 4th month of ATT.

#### **Case Presentation**

A 35-year-old non diabetic, non hypertensive immunocompetent female, with documented tubercular meningitis based on clinical, laboratory and radiological data ,with normal fundus and visual acuity without any history of tuberculosis and antituberculous drugs therapy (ATT) was started on first line ATT as combination of rifampicin, isoniazid. pyrazinamide and ethambutol, as well as corticosteroids for four weeks with gradual tapering. Following 4 months after starting the therapy she presented in our neurology outpatient department with complaints of headache and progressive diminution of vision in both eyes since 20 days.

After the initial improvement with ATT, she started to suffer vision diminution. On examination the best corrected visual acuity was 6/18 in right eye and finger counting of 1 metre in left eye (snellen). Bilateral intraocular pressures were normal. Funduscopy showed choroidal tuberculoma in left eye (Fig 1a and 1b). Rest of systemic examinations were unremarkable. CSF analysis showed raised proteins, normal sugar and lymphocytic pleocytosis. CSF culture was negative for tubercle bacilli. MRI brain axial view post contrast T1 weighted (Fig 2) showed multiple ring enhancing lesion clustered around optic chiasma in the suprasellar cistern, sella, interpeduncular fossa and also intracranially in bilateral frontoparietal region.

Clinical features and imaging findings were compatible with a diagnosis of TBM with multiple brain tuberculomas complicated by optochiasmatic and choroidal tuberculomas resulting in neuro-opthalmologic manifestations, possibly due to paradoxical response to treatment. ATT was continued along with high dose corticosteroids. 2 years later, her visual acuity was normal, and she had no residual visual symptoms.

#### Fig 1a

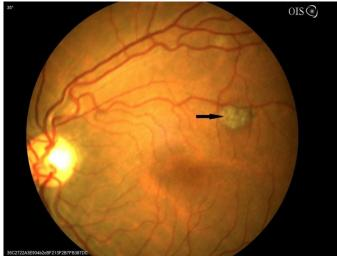

Left fundus photograph showing a choroidal tuberculoma (black arrow) temporal to optic disc

#### Fig 1b

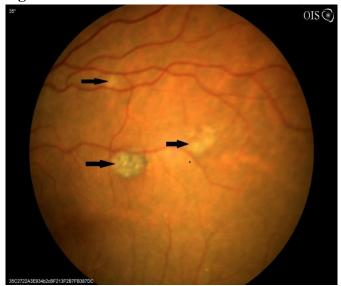

Left fundus photograph showing 3 choroidal tuberculoma (black arrows) more temporally to optic disc

# JMSCR Vol||05||Issue||11||Page 30094-30097||November

#### Figure-2

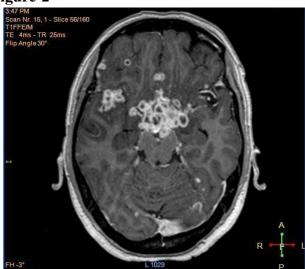

MRI BRAIN axial view Post-gadolinium enhanced T1W image in axial section showing multiple ring enhancing lesions clustered around optic chiasma and intracranially in frontoparietal region

#### Discussion

Paradoxical response is now increasingly being recognized as a cause of subsequent deterioration in cases of CNS tuberculosis despite adequate and appropriate therapy. Few cases have been reported regarding the paradoxical response in CNS tuberculosis. Ilir Ahmetgjekaj et al. reported paradoxical growth Optochiasmatic of Tuberculoma during the Treatment of Tuberculous Meningitis<sup>(2)</sup>. Pauranic et al reported two patients of TBM who developed tuberculoma during the course of regular chemotherapy and reviewed 12 similar cases collected from literature <sup>(3)</sup>. In context with paradoxical development of tuberculomas, we face serious problem regarding the diagnosis and management in the absence of positive tests of culture and sensitivity for Mycobacterium tuberculosis. One of the largest series of 10 patients with paradoxical response, reported from India suggested that close monitoring of patient with continuation of drugs already in use with addition of steroid, increasing the dose of drugs already in use and/or addition of second line ATT is the only the practical solution regarding the management<sup>(4)</sup>. In our case we continued with ATT with addition of high dose

steroid. On follow up of 24 months, she recovered with no residual visual deficit.

The duration of paradoxical response range from two weeks to 18 months after the initiation of ATT by various authors<sup>(5,6)</sup>. The interaction between host's immune response and the direct effect of mycobacterial products was suggested as a possible explanation for the paradoxical reaction  $(^{7,8)}$ .

Concurrent choroidal and intracranial tuberculomas is extremely rare and only two case reports were found in the literature <sup>(9,10)</sup> but as a paradoxical reaction , has yet not been reported. One must be aware of such a rare occurrence of paradoxical optochiasmatic and choroidal tuberculomas as a cause of visual impairment in the spectrum of tuberculosis and its treatment.

Early recognition of the paradoxical response, clinical judgement, regular follow up and continued ATT and steroid therapy may help in preserving the visual function.

### Source of funding: nil Conflict of interest: none

### References

- 1. Tsai MH, Huang YC, Lin TY. Development of tuberculoma during therapy presenting as hemianopsia. Pediatr Neurol 2004: 31(5):360-363.
- Ahmetgjekaj I, Muqaj Ks, Lascu Cl. Growth of Optochiasmatic Tuberculoma during the Treatment of Tuberculous Meningitis. Current Health Sciences Journal 2014: 40(3): 225-227.
- Pauranik A, Behari M, Maheshwari MC. Appearance of tuberculomas during treatment of tuberculous meningitis. Jpn J Med 1987: 26:332-4.
- Gupta M et al Paradoxical Response in Patients with CNS Tuberculosis. JAPI 2003: 51: 257-260.
- 5. Ajay SK, Lakhkar BB, Bhaskaranand N. Intracranial tuberculoma manifesting

2017

during treatment. Indian Paediatrics 1996: 33:231-3.

- Teoh R, Humphries MJ, O'Mahony G. Symptomatic intracranial tuberculoma developing during treatment of tuberculosis - A report of 10 patients and review of literature. Q J Med 1987: 241:449-60.
- Marshall BG, Chambers MA. Central nervous system tuberculosis - the paradox of the host immune response. J Infect 1998: 36:3-4.
- Van Bommel EF, Stiegelis WF, Schermers HP. Paradoxical response of intracranial tuberculomas during chemotherapy: an immunologic phenomenon? Neth J Med 1991: 38:126-30.
- Rahajoe NN.Miliary tuberculosis in children. A clinical review. Paediatr Indones. 1990: 30(9-10):233-240.
- Semlali S, El-Quassar A, Atmane M, Benkirane N, Chakir N, El-Hassani M, Benchekroune N, Berraho- Hamani A, Jiddane M. Pseudotumoral form of sclerochoroidal tuberculosis: a case report. J Radiol 2004:85:131-134.